



-Newsletter-
Volume 2 | | September 2014

Upcoming Events and Meetings

www.kneeocd.org/rock-members/calendar/

- **Thurs-Fri 1/22-1/23** – ROCK Research Meeting (Denver, CO)
- **March 24-28 2015** – AAOS annual meeting (Las Vegas, NV)

IRB updates

PROSPECTIVE COHORT STUDY

Approved:

- U Penn
- CT Children's

Submitted:

- BCH
- St. Luke's
- Cincinnati
- CHOP
- Sick Kids
- Rady
- Rocky Mtn.
- Washington

Status Unknown:

- TOA
- Wisconsin
- Kaiser Permanente

RCT

Approved:

- U Penn
- CT Children's
- BCH
- St. Luke's
- Cincinnati
- CHOP
- Rady
- Rocky Mtn.
- Washington
- Kaiser Permanente
- St. Thomas (TOA)
- Wisconsin

Pending:

- Sick Kids
- Singapore

In This Issue

PAGE 1

IRB
UPDATES

UPCOMING EVENTS AND
MEETINGS

PAGE 2

ENROLLMENT NUMBERS

WEBSITE TRAFFIC UPDATES

ROCK CASE OF THE MONTH

PAGE 3

ROCK IMAGE QUIZ

NEW KNEE OCD
PUBLICATIONS



Website Traffic Update

www.kneeocd.org

August 2014

- 678 sessions
- 2.04 pageviews per session
- 77 % new sessions

OF SITES APPEARING BEFORE Kneeocd.org, BASED ON GOOGLE SEARCHES:

- 'knee ocd' = 11
- 'Osteochondritis dissecans' = 35
- 'knee osteochondritis dissecans' = 23
- 'osteochondritis dissecans of the knee' = 24

Enrollment Numbers

Institution	Prospective Cohort Study	RCT Randomized Knees	RCT Pt enrolled within last month?
Boston Children's Hospital	37	8	✓
The Children's Hospital of Philadelphia	0	0	--
Cincinnati Children's Hospital Medical Center	0	0	--
Connecticut Children's Medical Center	17	6	--
Kaiser Permanente - LA	0	0	--
TOA - Nashville	13	1	--
Upenn	0	0	--
Rady Children's Hospital - San Diego	10	1	--
Rocky Mountain Hospital for Children	1	1	--
The Hospital for Sick Children - Toronto	0	0	--
St. Lukes Intermountain Orthopaedics	0	2	--
Washington University	1	1	--
Medical College of Wisconsin	2	2	--
Singapore	0	0	--
	81	22	

ROCK Case of the month

PowerPoint available at <http://kneeocd.org/category/case-discussion/>

Surgeon: Hank Chambers, MD

Institution: Rady Children's Hospital, San Diego

Case Summary: Bilateral Lateral Condyle Lesion with Valgus Deformities of Lower Extremities



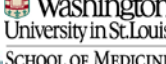

ROCK Image Quiz

Based off of ROCK Arthroscopy classifications, this OCD lesion would be classified as:

- A. Crater
- B. Wrinkle
- C. Locked Door
- D. Cue ball



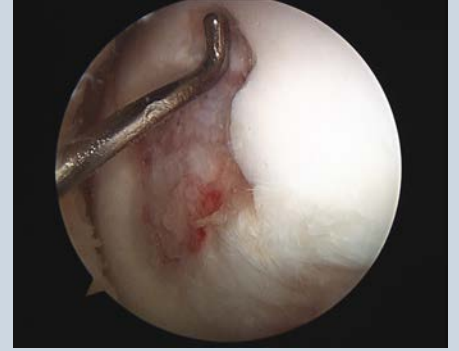

Knee OCD Publications

PDFS available at www.kneecd.org (Members: Literature Review)

Prevalence of Osteochondritis Dissecans of the Capitellum in Young Baseball Players: Results Based on Ultrasonographic Findings

Tetsuya Matsuura, MD, Naoto Suzue, MD, Toshiyuki Iwame, MD, Susumu Nishio, RMS, and Koichi Sairyo

The Orthopaedic Journal of Sports Medicine, 2(8), 2325967114545298

DOI: 10.1177/2325967114545298

